# A RARE PRESENTATION OF UNUSUAL BENIGN MULTICYSTIC THYROID SWELLING IN THE LATERAL PART OF NECK

# Ashok Kumar<sup>1</sup>, Vandana Singla<sup>2</sup>, Prem Chand<sup>3</sup>, Nisha<sup>4</sup>,

<sup>1</sup>Associate Professor Surgery, Department of General Surgery, Govt. Medical College, Patiala (Punjab) India – 147001 E-mail : akmettal@gmail.com <sup>2</sup>Lecture Pathology, Department of Pathology, Govt. Medical College, Patiala (Punjab) India – 147001 E-mail : vandanasingladr@gmail.com <sup>3</sup>Consultant( Ass. Prof.) Surgery, Department of Surgery, Govt. Medical College, Patiala (Punjab) India – 147001 E-mail : premchandsingl@gmail.com <sup>4</sup>Junior Resident Surgery, Department of General Surgery, Govt. Medical College, Patiala (Punjab) India – 147001 E-mail : nnisha81@gmail.com

# ABSTRACT

Thyroid swellings rarely present as cystic masses in neck laterally. Mostly cystic neck masses appearing in neck are usually benign. However, they may occasionally have a sinister origin and should be investigated rigrously.<sup>1</sup>

Thyroid cysts most often result from cystic degeneration in an adenomatous nodule. <sup>2</sup> Brachial Cysts, dermoid cysts and epidermoid cysts are the most common benign neck cysts.<sup>3</sup>

Presentation of thyroid tissue as a cystic mass in the lateral side of the neck is rare<sup>4</sup>.

We present a rare case of multicystic swelling in left supra-clavicular region of neck with no other thyrotoxic or pressure features . The swelling appeared to be malignant during surgery on gross examination, but turned to be a benign thyroid cyst by histopathological examination.

Keywords : multicystic, thyroid cyst, cystic degeneration

## INTRODUCTION

Mostly cystic neck masses appearing in the anterior or posterior triangle of the neck are usually benign. However, they may occasionally have a sinister origin and should be investigated rigrously.<sup>1</sup>

Thyroid cysts most often result from cystic degeneration in an adenomatous nodule. The risk of malignancy is low but increases to 14% for mixed solid and cystic lesions.<sup>2</sup>

Brachial Cysts, dermoid cysts and epidermoid cysts are the most common benign neck cysts.<sup>3</sup>

Presentation of thyroid tissue as a cystic mass in the lateral side of the neck is rare  $^4$ .

We report such a rare case of multi-cystic swelling of thyroid origin in lateral side of neck , extending from left supraclavicular region to right side of neck . Clincaiiy appeared to be malignant , which turned out to be true benign swelling.

## **CASE REPORT**

A female patient ,41-years old presented in surgery department with painless swelling on left side of the neck in supraclavicular region for last 3 years.

The swelling was small in size to start , and gradually increased to present size (8x6 cm) in last 6 months. The swelling was evident on left side of neck only and swelling did not move with deglutition or protrusion of tongue, consistency was variable. No cervical lymphadenopathy and no features of toxicity and pressure effects were present. Neck and chest X-Ray showed tracheal deviation to right side and foci of fine punctate calcification in the neck in thyroid region. An ultrasound of her neck showed a large well-defined multicystic swelling. Fine Needle Aspiration Cytology of the swelling showed straw colored fluid and features suggestive of benign cystic lesion.

156

#### Ashok Kumar et al; Unusual Benign Multicystic Thyroid

Patient was operated under general anesthesia. Horizontal incision given over the swelling and flaps raised. Swelling was dissected and swelling found to be multicystic, constituting cysts of variable size. Fluid in cyst was clear light brown in colour. Some cysts were intercommunicating and some non-communicating. Swelling was found extending towards right side of the neck crossing and deviating the trachea.

Swelling was adherent to external juglar vein, digastric muscle and to other surrounding structures. No Intrathoracic extension was present. Total excision of the multicystic swelling was done.

Postoperative period was uneventful except mild voice change. On histopathological examination of specimen, thyroid tissue found in some sections, exhibiting adenomatous goiter with mild papillary hyperplasia, cystic change, fibrosis, haemorrhages (recent and old) and many areas of dystrophic calcification.

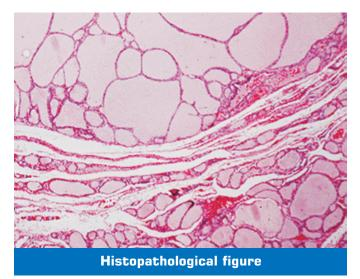

### DISCUSSION

Brachial Cysts, dermoid cysts and epidermoid cysts are the most common benign neck cysts, sometimes oropharyngeal and tonsillar tumours can also present as metastatic cystic masses in the neck.<sup>3</sup> Presentation of thyroid tissue as a cystic mass in the lateral side of the neck is rare <sup>4</sup>. Sometimes there can be central liquefaction of the lymph node metastasis from thyroid cancer or malignant transformation of the ectopic thyroid gland which results into formation of such cysts <sup>5</sup>.

Ultrasonography is helpful in distinguishing such cysts into benign or malignant. Cysts having more solid composition, hypoechoic, microcalcifications, irregular margins and increased intra nodular vascularity are more likely to be malignant<sup>6</sup>.

Nearly 40% of lymph node metastasis from papillary carcinoma of thyroid can undergo liquefactive degeneration and may present as benign cystic neck swelling<sup>7</sup>.

Ultrasound guided FNAC and raised thyroglobulin levels of aspirated fluid from cysts can help in deciding the origin and presence of neoplasia in such cystic neck swellings<sup>8</sup>.

## CONCLUSION

Unusual presentation of thyroid malignancies like solitary cystic nodal mass or multi-cysic mass in neck must be considered.

Ultrasound guided FNAC can help in differentiating benign from malignant cystic lesion from neck.

Aspirated fluid thyroglobulin and thyroid transcription factor levels may help to differentiate cystic thyroid carcinomas from benign cystic of benign cystic swelling.

The complete excision is the cure for this type of benign thyroid swelling.

## REFERENCES

- H. Seven, A. Gurkan, U. Cinar, C.Vural and S. Turgut, "Incidence of occult thyroid carcinoma metastases in lateral cervical cysts." American Journal of Otolaryngology, vol. 25, no. 1, pp. 11-17,2004.
- Douglas P. Clark , William C. Faquin. "Cystic lesions of thyroid", Thyroid Cytopathology, Essentials in Cyto-Pathology. Volume 8. pp109-124,2010.
- 3. T. Nakagawa , T. Takashima and K.Tomiyama, "Differential Diagnosis of lateral cervical cyst

## Ashok Kumar et al; Unusual Benign Multicystic Thyroid

www.ijbms.com

and solitary cystic lymph node metastasis of occult thyroid papillary carcinoma," Journal of Laryngology and otology, Vol 115, no 3,pp 240-242,2001.

- J.N. Attie, M.Setzin and I. Klein, "Thyroid carcinoma presenting as an enlarged cervical lymph node," American Journal of Surgery, Vol 166, no. 4, pp 428-430, 1993.
- C. F. Loughran, "Case report: Cystic lymph node metastases from occult thyroid carcinoma: a sonographic mimic of branchial cleft cyst," Clinical Radiology, Vol 43, no 3, pp 213-214, 1991.
- M.C. Frates, C. B. Benson, J.W. Charboneau et al., "Management of thyroid nodules detected at US: society of Radiologists in Ultrasound consensus conference statement," Ultrasound Quarterly, Vol. 22, no 4, pp 231-238,2006.
- H. J. Tae, D. J. Lim, K.H. Baek et al., "Diagnostic value of ultrasonography to distinguish between benign and malignant lesions in the management of thyroid nodules, "Thyroid, Vol. 17, no.5, pp. 461-466,2007.
- 8. P.Wunderbaldinger, M. G. Harisinghani, P.F. Hahn et al., "Cystic lymph node metastases in papillary thyroid carcinoma", American Journal Of Roentgenology, Vol. 178, no 3, pp 693-697,2002.